

About the Case

A 40-year-old male patient was unhappy with the discoloration on his maxillary right lateral incisor that appeared after endodontic treatment. An internal bleaching treatment had not resulted in the desired outcome, so a restorative treatment was needed to obtain a tooth shade similar to that of the adjacent teeth.

Challenge

The patient refused to accept any treatment procedure that involved a conventional tooth preparation, such as a ceramic veneer. The available space was scarce and it clearly wouldn't accommodate a conventional composite in the thickness required to mask the discoloration. The use of 3M[™] Filtek[™] Universal Restorative Shade A1 and the Pink Opaquer seemed promising. It was hoped this solution would help overcome the challenge of working with thin layers and still mask the discolored tooth structure.

Outcome

The patient was happy with the final result of the treatment. Even with a very thin layer of Pink Opaquer, it was possible to mask the discoloration.

The layer thickness of the Pink Opaquer can be increased to 1 millimeter in cases with more severe discolorations.





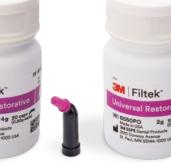

Clinical Case Dr. Paulo Monteiro

Non-invasive restorative treatment of a discolored lateral incisor

Clinical dentistry and photography by Dr. Paulo Monteiro

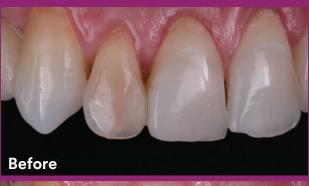

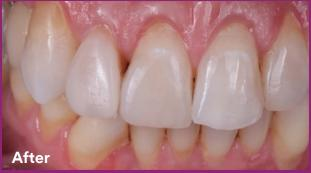

See a step-by-step Case Overview on back.

About Dr. Paulo Monteiro

Dr. Paulo Monteiro obtained his doctorate of dental medicine at the Instituto Superior de Ciências da Saúde Egas Moniz (ISCSEM) in Caparica, Portugal, where he developed a passion for esthetic dentistry. He completed the postgraduate program in Esthetic and Restorative Dentistry at ISCSEM in 2005. Dr. Monteiro is coordinator of and professor in the restorative postgraduate program, Aesthetic and Restorative Dentistry, at Instituto Universitário Egas Moniz. He has an exclusive dental practice in Lisbon that focuses on esthetic and cosmetic dental treatments.

Case Overview

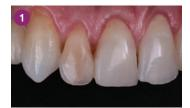

INITIAL SITUATION: Frontal view of the upper jaw with an internally discolored maxillary right lateral incisor that followed endodontic treatment.

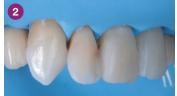

The working field was isolated. The surface of the lateral incisor was blasted with the 3M™ CoJet™ System, in order to create a microretentive structure best for bonding.

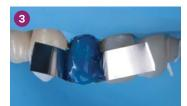

The roughened enamel was etched with 3M™ Scotchbond™ Universal Etchant for 15 seconds. In order to protect the adjacent teeth from the etching gel, a metal matrix strip was placed.

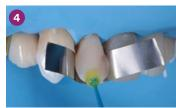

3M™ Scotchbond™ Universal
Adhesive was placed. As
recommended by the manufacturer,
the product was rubbed into the
tooth surface for 20 seconds,
treated with a gentle stream of air
until the layer appeared rigid and
light cured for 10 seconds.



A very thin layer of the Pink
Opaquer was placed and light
cured for 20 seconds. The
material has a relatively high
viscosity and was complimented
by 3M™ Filtek™ Universal
Restorative's creamy handling.

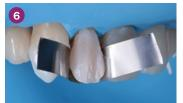

Appearance of the tooth after modeling this layer of Pink Opaquer. It could be worked with ease and had minimal layer thickness.



Filtek Universal Restorative
Shade A1 was dispensed from the
capsule onto the tooth surface.
There was no need to adjust shade
selection due to the use of the
Pink Opaquer.

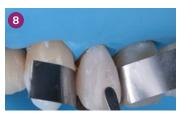

Modeling of the top layer of composite, which was also very thin.

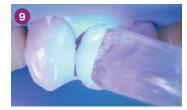

Restoration was light cured for 10 seconds through a layer of glycerin gel. The gel was used to minimize the formation of an oxygen inhibition layer and increase the degree of polymerization. This, in turn, facilitated surface polishing.

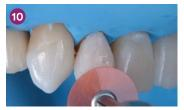

The restoration was contoured using a 3M™ Sof-Lex™ Extra Thin Finishing and Polishing Disc.

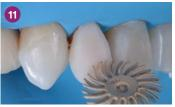

The restoration surface was polished with the beige prepolishing spiral of the 3M™ Sof-Lex™ Diamond Polishing System.

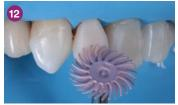

Final high-gloss polishing was done with the pink diamond polishing spiral of the 3M™ Sof-Lex™ Diamond Polishing System.

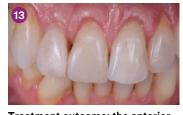

Treatment outcome: the anterior teeth and the restoration had a similar shade.

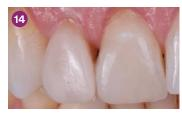

FINAL RESULTS: Close-up view of the restored lateral incisor.

Refer to Instructions for Use (IFU) for complete product information.

To learn more: www.3M.com/FiltekUniversal

3M

3M Oral Care 2510 Conway Avenue St. Paul, MN 55144-1000 USA

Phone 1-800-634-2249 Web 3M.com/dental 3M Canada Post Office Box 5757 London, Ontario N6A 4T1 Canada

Phone 1-888-363-3685

3M, CoJet, Filtek, Scotchbond and Sof-Lex are trademarks of 3M or 3M Deutschland GmbH. Used under license in Canada. © 3M 2019. All rights reserved.